Acta Veterinaria Brasilica

Journal homepage: https://periodicos.ufersa.edu.br/index.php/acta/index

Short Communications

# Mucosa cytopathology for research of Sinegaglia-Lentz corpuscles in canine distemper

Citopatologia de mucosa para pesquisa de corpúsculos de *Sinegaglia-Lentz* na cinomose canina

Fabiana Carvajal de Carvalho<sup>1</sup>, Tamyres Izarelly Barbosa da Silva<sup>1</sup>, Patrícia Fernandes Nunes da Silva Malavazi<sup>1</sup>, Leonardo Augusto Kohara Melchior<sup>1</sup>

<sup>1</sup> Universidade Federal do Acre

### ARTICLE INFO

Article history Received 08 April 2020 Accepted 04 May 2020

*Keywords:* Dogs Viral inclusions *Morbillivirus* 

## ABSTRACT

Canine distemper (CD) is a multisystemic and infectious disease caused by a Morbillivirus. The search for viral inclusions by mucosal cytology is a low cost and high practical alternative, which establishes the definitive diagnosis of CD, but is little reported in the literature. The objective was to encourage the use of mucosal cytopathology to identify Sinegaglia-Lentz corpuscles in the veterinary routine as an alternative or complementary to blood screening, providing a selection of photographs of the viral inclusions. Selected were 16 dogs with classic systemic or neurological disorders and positive for the chromatographic immunoassay for CD. Samples of the conjunctival, nasal and genital epithelium were collected with the aid of a sterile swab for making slides. Whole blood was also collected to make a blood smear. The slides were stained with a fast panoptic and observed by optical microscopy to directly search for eosinophilic viral inclusions, at 40 and 100x magnification. Sinegaglia-Lentz corpuscles were detected in nine of the 16 dogs (56.25%), five in conjunctival mucosa (41.65%), three in nasal mucosa (25%), one in genital mucosa (8.33%) and three in blood smear (25%). It is concluded that mucosa cytopathology, especially conjunctival, for Sinegaglia-Lentz research is an auxiliary tool for the early and definitive diagnosis of canine distemper. However, the absence of viral inclusions in these samples does not rule out the possibility of the disease.

# RESUMO

A cinomose canina (CC) é uma doença multissistêmica e infectocontagiosa causada por um Morbillivirus. A pesquisa de inclusões virais por citologia da mucosa é uma alternativa de baixo custo e alta praticidade, que estabelece o diagnóstico definitivo da CC, mas pouco relatada em literatura. Objetivou-se encorajar o uso da citopatologia da mucosa para identificar corpúsculos de Sinegaglia-Lentz na rotina veterinária como alternativa ou complementar à triagem no sangue, fornecendo uma seleção de fotografias das inclusões virais. Foram selecionados 16 cães com distúrbios sistêmicos ou neurológicos clássicos e positivos ao imunoensaio cromatográfico para CC. Amostras do epitélio conjuntival, nasal e genital foram coletadas com auxílio de swab estéril, para confecção de lâminas. O sangue total também foi colhido para confecção de esfregaço sanguíneo. As lâminas foram coradas com panóptico rápido e observadas por microscopia óptica para pesquisa direta de inclusões virais eosinofílicas, em ampliação de 40 e 100x. Os corpúsculos de Sinegaglia-Lentz foram detectados em nove dos 16 cães (56,25%), cinco em mucosa conjuntival (41,65%), três em mucosa nasal (25%), um em mucosa genital (8,33%) e três em esfregaço de sangue (25%). Concluise que a citopatologia de mucosa, sobretudo conjuntival, para pesquisa de Sinegaglia-Lentz é uma ferramenta auxiliar ao diagnóstico precoce e definitivo da cinomose canina. Contudo, a ausência de inclusões virais nestas amostras não descarta a possibilidade da doença.

Palavras-chave: Cães Inclusões virais Morbillivirus

\* Corresponding author: <u>tamyres\_ibs@hotmail.com</u>



#### **INTRODUCTION**

Canine distemper (CD) is a multisystemic and infectious disease caused by a *Morbillivirus* in the family *Paramyxoviridae* (UHL *et al.*, 2019). It has high morbidity and mortality and worldwide distribution. The disease has no seasonality or predilection for sex or race, but mainly affects young animals (HEADLEY *et al.*, 2012; COSTA *et al.*, 2019; DIGANGI *et al.*, 2019; GREEN *et al.*, 2020).

Although quite suggestive, the clinical picture presents variable symptoms, related to gastrointestinal, respiratory and neurological disorders. In addition, infected dogs develop immunosuppression, allowing secondary infections by opportunistic agents (RENDON-MARIN *et al.*, 2019). Thus, laboratory tests are necessary for differential diagnosis (BARBOSA *et al.*, 2011).

For diagnosis, sophisticated techniques such as immunoenzymatic assay, viral isolation, direct immunofluorescence, viral seroneutralization and PCR (polymerase chain reaction) can be used. However, these tests are expensive and require technical training and specific laboratory equipment (YI *et al.*, 2017; WANG *et al.*, 2018; LIU *et al.*, 2019; MICHELAZZO *et al.*, 2020).

The search for inclusion corpuscles by blood or mucosal cytology is a viable alternative due to its low cost, practicality and speed of performance. Observation of inclusion bodies establishes the definitive diagnosis of CD, given its specificity for viral species. These inclusions are nucleocapsid aggregates and cell residues resulting from replication of the distemper virus during the viremic phase and can be visualized in the cytoplasm of blood, endothelial or epithelial cells under eosinophilic staining (MARTINS; LOPES; FRANÇA, 2009; NOLETO *et al.*, 2011; GRANJEIRO *et al.*, 2020).

However, the methodology is little used for the mucosa, with blood smear being the predominant technique (VICENTE; ABREU; PASSOS, 2010). Although inclusions in the cells of the ocular or genital mucosa are characterized as pathognomonic, there are few studies in the literature on the subject, and no illustrations of corpuscles found in epithelial cells. These illustrations serve as a model for other veterinarians who wish to use the technique in their clinical routine.

In this context, the objective was to encourage the use of mucosal cytopathology to identify *Sinegaglia-Lentz* bodies in the veterinary routine as alternative or complement to blood screening, providing a selection of photographs of viral inclusions.

#### MATERIAL AND METHODS

The study was carried out according to the ethical principles of animal experimentation, approved by the Animal Use Ethics Committee of the Federal University of Acre, under license number 81/2015.

For non-probabilistic convenience (ROUQUAYROL; GURGEL, 2017), 16 unvaccinated dogs were selected, regardless of sex, age and breed, with classic systemic or neurological disorders (RENDON-MARIN *et al.*, 2019) and positive to the chromatographic immunoassay for qualitative detection of IgG antibody against canine distemper virus (Alere®, São Paulo, Brasil). Thus, the sample profile was made up of males (50% - 8/16) and females (50% - 8/16), with age group less than six months (43.75% - 7/16), between six months and one year (31.25% - 5/16) and greater than one year (25% - 4/16), of different racial patterns or without defined ration (43.75% - 7/16).

Samples of the conjunctival, nasal and genital epithelium were collected with the aid of a sterile swab, which was introduced with rotational movements in the respective cavities (Fig. 1). The biological material was transferred to glass slides with scrolling movements, and Diff Quick stain was used. An aliquot of the whole blood was also used to make a blood smear and search for viral inclusion (THRALL, 2015; ATHANASIOU *et al.*, 2018).

Figure 1. Canine sample collection with distemper. A) Nasal epithelium sample; B) Sample of conjunctival epithelium; C) Sample of genital epithelium.

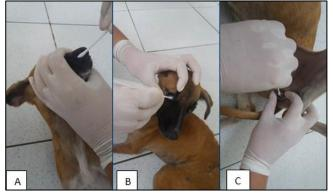

The search for *Sinegaglia-Lentz* corpuscles was performed by optical microscopy, with 40x and 100x magnification, considering as positive the eosinophilic staining inclusions in the leukocyte, erythrocyte or epithelial cell cytoplasm, with an average diameter between 600 and 1,000 nm (ATHANASIOU *et al.*, 2018). The results were analyzed using descriptive statistics (ROUQUAYROL; GURGEL, 2017).

#### **RESULTS AND DISCUSSION**

Sinegaglia-Lentz corpuscles were detected in nine of the 16 dogs (56.25%), five in conjunctival mucosa (41.65%) (Fig. 2), three in nasal mucosa (25%) (Fig. 3) and one in the genital mucosa (8.33%) (Fig. 4). Comparatively, in three blood smear samples (25%) (Fig. 5) viral inclusions were also identified.

Figure 2. *Sinegaglia-Lentz* corpuscles in conjunctival mucosa samples. Obj. 100x.

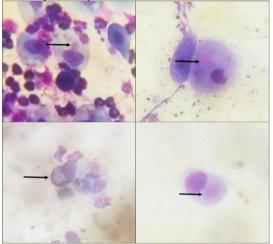

Figure 3. *Sinegaglia-Lentz* corpuscles in nasal mucosa samples. Obj. 100x.

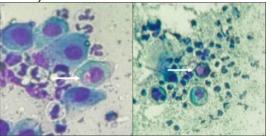

Figure 4. *Sinegaglia-Lentz* corpuscles in genital mucosa samples. Obj. 100x.

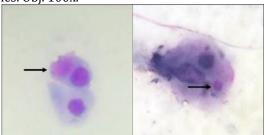

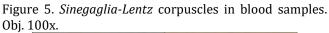

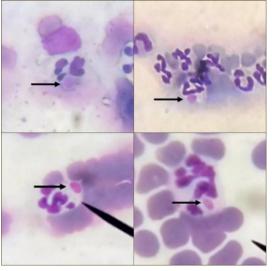

Variations in relation to the morphology of the corpuscles were also evidenced. When evaluating blood smears, the inclusions are well delimited, oval and of equivalent dimensions. However, in mucosal cytopathology, the inclusions had variable and poorly defined dimensions. It was also observed that, depending on the type of sample, the presence of cellular debris and amorphous material can moderately hinder the visualization of the corpuscles.

Scheigert *et al.* (2008), when analyzing a small population of dogs with clinical suspicion of CD, identified inclusion bodies in 38.8% of the blood smear samples, but none in eye cytopathology. Similarly, Cowell *et al.* (2009) claim that these corpuscles are rarely found in epithelial cells. However, this study corroborated the results found by Gonçalves *et al.* (2012), who tested two dogs with clinical suspicion of CD and found corpuscles in the epithelial cells of both.

Although blood is classically selected as a sample to detect *Sinegaglia-Lentz* corpuscles (VICENTE; ABREU; PASSOS, 2010; SOUSA *et al.*, 2015), in this study, the samples obtained from the conjunctival mucosa were more efficient. It is known that during the neurological phase of CD, low viremia occurs, however, viral persistence in ocular tissue is observed for a long period, resulting in nucleocapsid aggregates in the epithelial cell cytoplasm (MARTINS; LOPES; FRANÇA, 2009; HEADLEY *et al.*, 2012; GRANJEIRO *et al.*, 2020), which can justify the results found.

The rapid diagnosis of CD is essential to establish the prognosis and assist in the early therapeutic management of the disease, optimizing the chances of successful treatment (AMUDE *et al.*, 2012). However, the clinical presentation is not always evident. Thus, although underused in the veterinary routine (ATHANASIOU *et al.*, 2018), mucosa cytopathology for *Sinegaglia-Lentz* research is an alternative or complementary tool for the definitive diagnosis of CD. However, the non-visualization of viral inclusions in conjunctival samples does not rule out the possibility of the disease.

#### CONCLUSIONS

Mucosa cytopathology, especially conjunctival, for *Sinegaglia-Lentz* corpuscles research is an auxiliary tool for the early and definitive diagnosis of canine distemper. However, the absence of viral inclusions in these samples does not rule out the possibility of the disease.

#### REFERENCES

AMUDE, A. M. et al. Clinical syndromes of nervous distemper in dogs initially presented without conventional evidences of CDV infection. Semina: Ciências Agrárias, v. 33, n. 6, p. 2347-2358, 2012.

ATHANASIOU, L. V. et al. Evaluation of a direct immunofluorescent assay and/or conjunctival cytology for detection of canine distemper virus antigen. Viral Immunology, v. 31, n. 3, p. 272-275, 2018.

BARBOSA, T. S. et al. Avaliação laboratorial da cinomose canina – estudo retrospectivo de 25 casos no município de Araçatuba, SP. Revista de Ciências Agroveterinárias, v. 10, n. 2, p. 113-118, 2011.

COSTA, V. G. D. et al. Molecular and serological surveys of canine distemper virus: A meta-analysis of cross-sectional studies. PLoS One, v. 14, n. 5, p. 1-19, 2019.

COWELL, R. L. et al. Diagnóstico citológico e hematologia de cães e gatos. 3. ed. São Paulo: MedVet; 2009. 476 p.

DIGANGI, B. A. et al. Prevalence and risk factors for the presence of serum antibodies against canine distemper, canine parvovirus, and canine adenovirus in communities in mainland Ecuador. Veterinary Immunology and Immunopathology, v. 218, p. 1-5, 2019.

GONÇALVES, P. G. P. et al. Diagnóstico de cinomose em dois cães utilizando o kit SensPERT C® associado à técnica de citodiagnóstico da conjuntiva ocular e esfregaço sanguíneo. In: SIMPÓSIO DE PRODUÇÃO ACADÊMICA DA UNIVIÇOSA, 4., 2012, Viçosa. Anais... Viçosa: 2012. p. 155-160.

GRANJEIRO, M. D. B. et al. First report of a canine morbillivirus infection in a giant anteater (*Myrmecophaga tridactyla*) in Brazil. Veterinary Medicine and Science, p. 1-6, 2020.

GREEN, L. et al. Distemper encephalomyelitis presenting with lower motor neuron signs in a young dog. Journal of the American Animal Hospital Association, v. 56, n. 2, p. 127-132, 2020.

HEADLEY, A. S. et al. Epidemiological features and the neuropathological manifestations of canine distemper virus-induced infections in Brazil: a review. Semina: Ciências Agrárias, v. 33, n. 5, p. 1945-1978, 2012.

LIU, D. et al. One-step triplex PCR/RT-PCR to detect canine distemper virus, canine *parvovirus* and canine *kobuvirus*. Journal of Veterinary Medical Science, v. 81, n. 7, p. 1040-1042, 2019.

MARTINS, D. B.; LOPES, S. T. A.; FRANÇA, R. T. Cinomose Canina – Revisão de Literatura. Acta Veterinaria Brasilica, v. 3, n. 2, p. 68-76, 2009.

MICHELAZZO, M. M. Z. et al. Immunohistochemical evidence of canine *morbillivirus* (canine distemper) infection in coatis (*Nasua nasua*) from Southern Brazil. Transboundary and Emerging Diseases, p. 1-7, 2020.

NOLETO, P. G. et al. Corpúsculos de Lentz em um cão com 10 dias de idade. Bioscience Journal, v. 27, n. 1, p. 112-115, 2011.

RENDON-MARIN, S. et al. Tropism and molecular pathogenesis of canine distemper virus. Virology Journal, v. 16, n. 1, p. 1-15, 2019.

ROUQUAYROL, M. Z.; GURGEL, M. Epidemiologia e Saúde. 8. ed. Rio de Janeiro: MedBook, 2017.

SCHEIGERT, A. et al. Frequência de corpúsculos de inclusão de Lentz em células sanguíneas e oculares de cães suspeitos de cinomose atendidos no Hospital Veterinário da Faculdade Integrado de Campo Mourão – PR. Campo Digital, v. 1, n. 2, p. 90-92, 2008.

SOUSA, R. A. et al. Achados hematológicos em cães com cinomose em Bom Jesus/PI. Enciclopédia Biosfera, v. 11 n. 22, p. 1-10, 2015.

THRALL, M.A. Hematologia e Bioquímica Clínica Veterinária. 2. ed. São Paulo: Roca, 2015, 678p.

UHL, E. W. et al. New world origin of canine distemper: Interdisciplinary insights. International Journal of Paleopathology, v. 24, p. 266-278, 2019.

VICENTE, A.F.; ABREU, A.P.M.; PASSOS, A.A.M.S. Perfil hematológico de cães infectados naturalmente por cinomose com presença de corpúsculo de *Sinegaglia Lentz*, em Vassouras – RJ. Revista de Saúde, v. 1, n. 1, p. 49-54, 2010.

WANG, J. et al. A fast and simple one-step duplex PCR assay for canine distemper virus (CDV) and canine coronavirus (CCoV) detection. Archives of Virology, v. 163, n. 12, p. 3345-3349, 2018.

YI, L. et al. Identification of a novel linear B-cell epitope using a monoclonal antibody against the carboxy terminus of the canine distemper virus nucleoprotein and sequence analysis of the identified epitope in different CDV isolates. Virology Journal, v. 14, n. 1, p. 187, 2017.